

FIG. 1

FIG. 2

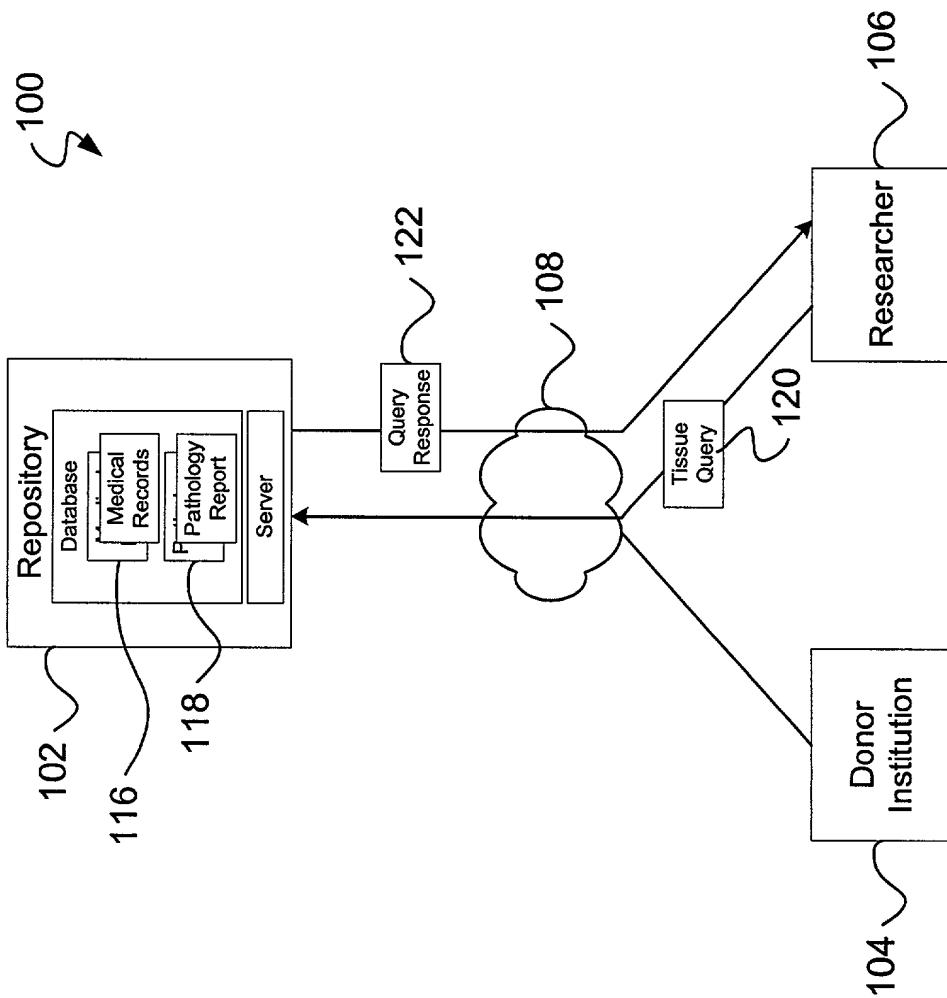

FIG. 3

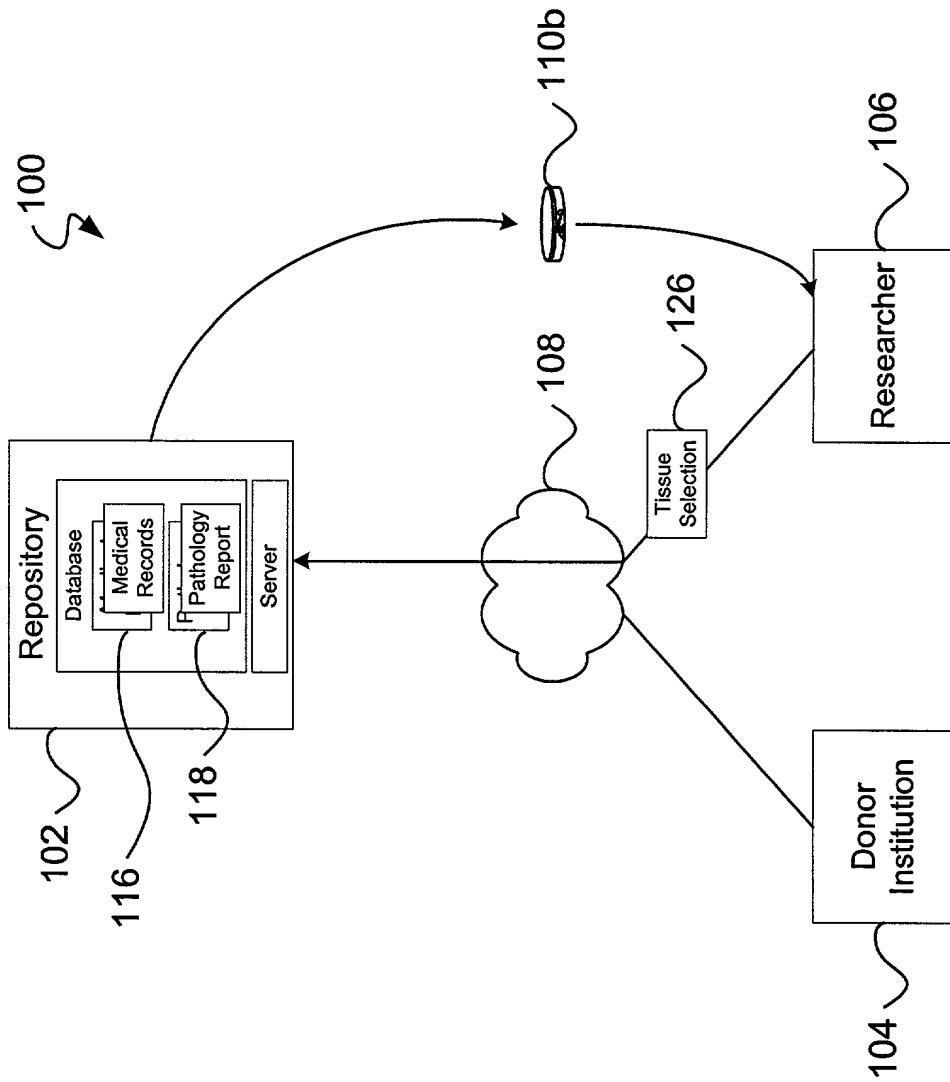

FIG. 4



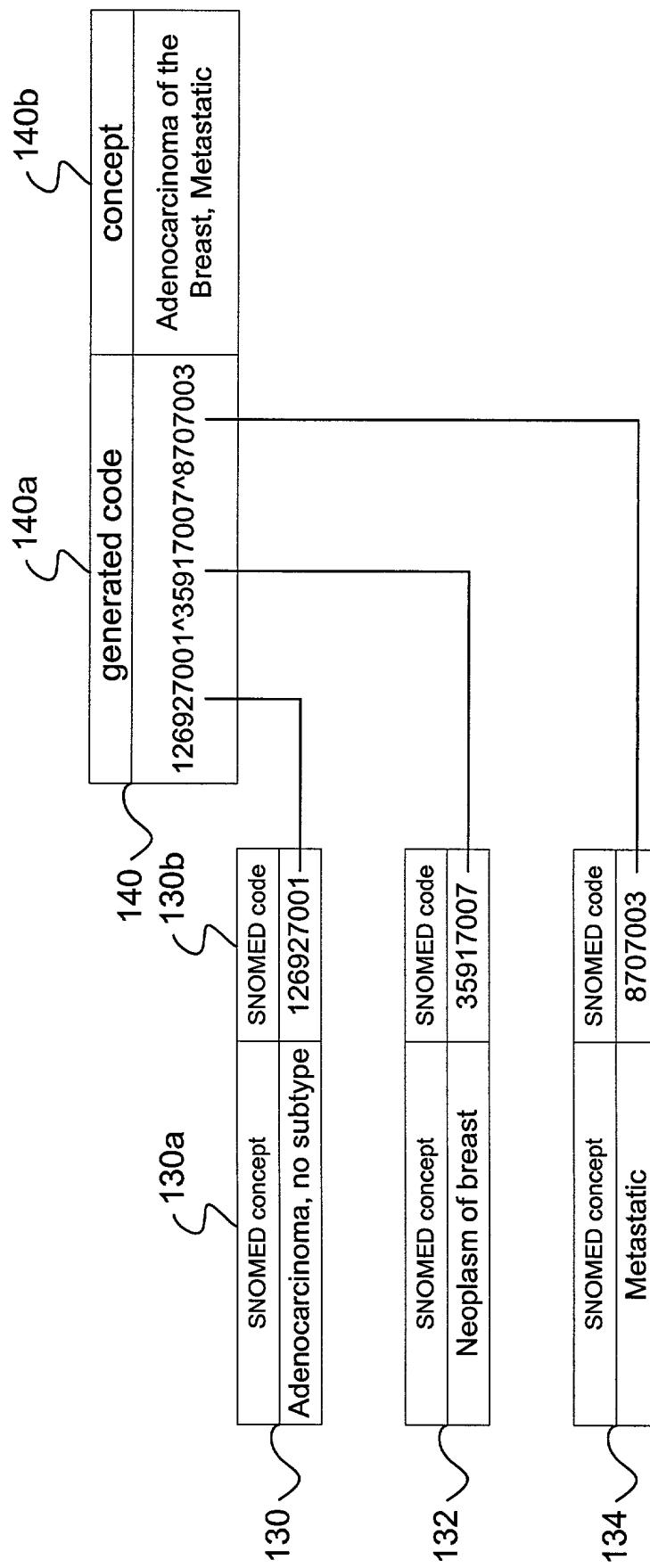

Diagnosis:	<input type="checkbox"/> Neoplasm	152	<input type="checkbox"/> Non-neoplasm	150	<input type="checkbox"/> Other disease	154	<input type="checkbox"/> No pathology	156
Format:	<input type="checkbox"/> All	<input checked="" type="checkbox"/> Frozen	<input type="checkbox"/> Paraffin	158	<input type="checkbox"/> Diseased	<input type="checkbox"/> Normal	<input type="checkbox"/> Mixed	160
Appearance: <input checked="" type="checkbox"/> All								
<input type="button" value="Run Query"/> 162								

FIG. 5

Ardais ID: A10000008998	
Ardais Doctor Specimen Pathology	
Case ID*	C10000008998 <input type="button" value="Print"/>
Pathology Report Date*	09 <input type="button" value="1"/> - 2001 <input type="button" value="Print"/>
Procedure*	Gastrectomy, sub
Other Procedure	N/A
Pathology Diagnosis*	Select Diagnosis
Other Diagnosis	N/A
Tissue*	Select Tissue
Other Tissue	N/A
Tissue Size (cm x cm x cm)	<input type="text"/> X <input type="text"/> X <input type="text"/> Not Specified <input type="checkbox"/>
Tissue Weight (gm)	<input type="text"/> Not Specified <input type="checkbox"/>
Histological Type	Select Type <input type="button" value="Print"/>
Histological Nuclear Grade	Select Grade <input type="button" value="Print"/>

3 1 IHC Data - Histology - Malignant Informant Explained

Adenocarcinoma of stomach
 Adenocarcinoma of stomach, intestinal type
 Adenocarcinoma of stomach, metastatic
 Adenocarcinoma of stomach, signet ring cell type
 Adenocarcinoma, metastatic, consistent with colon primary
 Adenocarcinoma, metastatic, consistent with rectal primary
 Adenocarcinoma, metastatic, consistent with gastic primary
 Adenoma of cecum
 Adenoma of cecum, tubular
 Adenoma of colon
 Adenoma of colon, tubular
 Adenoma of colon, vilous
 Adenoma of liver
 Adenoma of pancreas, microcystic
 Adenoma of parotid gland, pleomorphic, cellular

FIG. 6

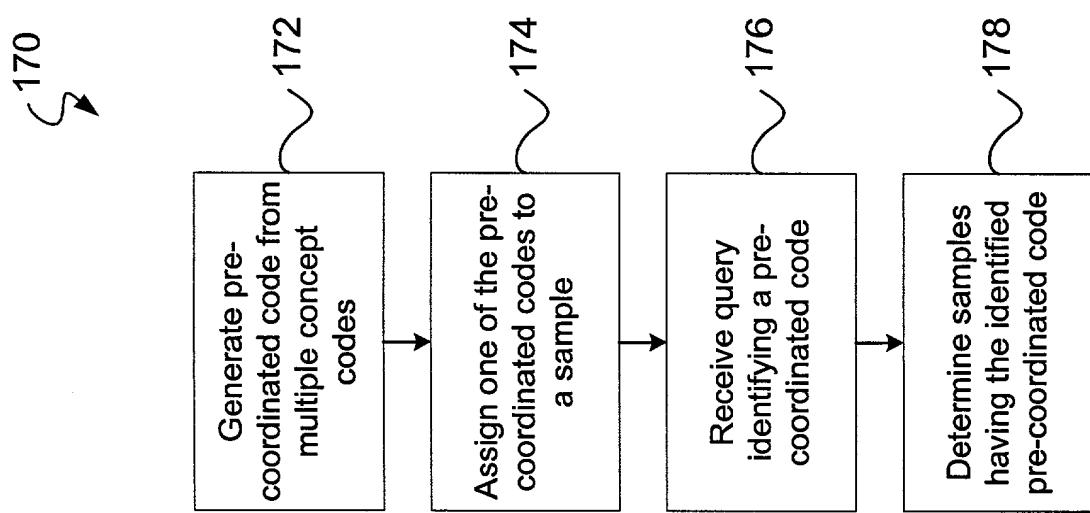

FIG. 7